# Point of Care

The "Point of Care" section answers everyday clinical questions by providing practical information that aims to be useful at the point of patient care. The responses reflect the opinions of the contributors and do not purport to set forth standards of care or clinical practice guidelines. This month's contributors are from McGill University's faculty of dentistry.



# QUESTION 1

What is the recommended dental management for patients who are receiving oral bisphosphonate therapy?

# Background

By decreasing osteoclastic activity, bisphosphonate drugs decrease rates of bone resorption, resulting in an increase in bone mass when given to patients with osteoporosis. They also have therapeutic effects for patients with rarer metabolic bone diseases such as Paget's disease and osteogenesis imperfect aand for cancer patients with metastases to bone. Two forms of bisphosphonate treatment are currently available — oral (Table 1) and intravenous (see article on p. 618). Most patients receiving bisphosphonate therapy who are encountered in the general dental setting are receiving oral treatment, usually for osteoporosis.

#### **Management Advice**

It has been hypothesized, though not proven, that oral bisphosphonate therapy may be associated with osteonecrosis of the jaw. The scientific data for cases of bisphosphonate-related osteonecrosis of the jaw (BRONJ) are incomplete, and the vast majority of patients receiving oral bisphosphonate therapy do not experience any oral complications.<sup>2</sup> As such, patients should be informed that the health benefits of oral bisphosphonate therapy far outweigh the minimal risk (if any) of BRONJ. In addition, good oral hygiene, accompanied by regular dental care, is the best way to minimize this risk, if it exists. Patients receiving bisphosphonate therapy should be advised to contact their dentist if any problem develops in the oral cavity. In general, patients who are taking oral bisphosphonates without other risk factors (**Box 1**) can be treated according to normal protocols and procedures, including surgery.

For patients receiving oral bisphosphonate therapy, dental treatment recommendations are similar to those for patients not taking the medication, as described in the following sections.

#### **Restorative and Prosthetic Dentistry**

All restorative procedures may be performed. At present, there is no evidence that malocclusion or occlusal forces increase the risk of BRONJ. Prosthodontic appliances should be adjusted for fit to avoid mucosal irritation.<sup>2</sup>

#### **Periodontal Diseases**

Treatment protocols are similar to those for the general population (i.e., patients not taking the medication).<sup>2</sup>

Generic name	Brand name	Indications	
Alendronate	Fosamax	Osteoporosis, Paget's disease	
	Fosavance	Osteoporosis	
Clodronate	Bonefos, Clasteon	Bone metastases of malignant tumours, hypercalcemia of malignancy	
Etidronate	Didrocal	Osteoporosis	
	Didronel	Paget's disease	
Risedronate	Actonel	Osteoporosis, Paget's disease of bone	
	Actonel Plus Calcium	Osteoporosis	

Table 1 Bisphosphonates currently available in Canada for oral administration<sup>1</sup>

- **Box 1** Risk factors for bisphosphonate-related osteonecrosis of the jaw in patients receiving oral bisphosphonate therapy<sup>2,3</sup>
  - Concomitant use of estrogen or glucocorticoids
  - Comorbid conditions (e.g., malignancy)
  - Poorly fitting dental appliances
  - Intraoral trauma
  - Presence of tori or other bony exostoses
  - Pre-existing dental or periodontal disease
  - Older age (> 65 years)
  - Alcohol and/or tobacco use

#### Oral and Maxillofacial Surgery

Treatment protocols are similar to those for the general population (i.e., patients not taking the medication), unless other risk factors are present (**Box 1**). In such cases, conservative surgical technique, with primary tissue closure, should be considered when extractions or surgery are necessary (including elective dentoalveolar surgical procedures such as implant placement, reduction of tori or extraction of asymptomatic teeth).<sup>2</sup>

Patients may use a chlorhexidine-containing rinse immediately before and after surgical procedures. Systemic antibiotic therapy may be considered for perioperative prophylaxis or if there is evidence of infection.

#### Endodontics

If the tooth is salvageable, endodontic treatment is preferred to extractions or surgical manipulation. If extractions or surgical manipulations are necessary, such procedures should follow the recommendations discussed in the section "Oral and Maxillofacial Surgery" above.  $\Rightarrow$ 

#### **THE AUTHORS**

**Ms. Minyue Dai** is a fourth-year dental student at the faculty of dentistry, McGill University, Montreal, Quebec.

*Ms. Yang Li* is a fourth-year dental student at the faculty of dentistry, McGill University, Montreal, Quebec.

**Dr. Timothy W. Head** is an associate professor at the faculty of dentistry, McGill University, Montreal, Quebec.

**Dr. Marc D. McKee** is a professor at the faculty of dentistry, McGill University, Montreal, Quebec.

**Dr. Simon D. Tran** is an assistant professor at the faculty of dentistry, McGill University, Montreal, Quebec. Email: simon.tran @mcgill.ca

#### References

1. Compendium of Pharmaceuticals and Specialties (CPS): the Canadian Drug Reference for Health Professionals. 42nd ed. Ottawa (ON): Canadian Pharmacists Association; 2007.

2. American Dental Association Council on Scientific Affairs. Dental management of patients receiving oral bisphosphonate therapy: expert panel recommendations. *J Am Dent Assoc* 2006; 137(8):1144–50.

3. Khosla S, Burr D, Cauley J, Dempster Dw, Ebeling PR, Felsenberg D, and others. Bisphosphonate-associated osteonecrosis of the jaw: report of a task force of the American Society for Bone and Mineral Research. *J Bone Miner Res* 2007; 22(10):1479–90.

# QUESTION 2

What is the recommended dental management for patients who are receiving intravenous bisphosphonate therapy?

# Background

Since 2003, dentists have been observing osteonecrosis of the jaw as a potential complication of intravenously administered bisphosphonate therapy. Bisphosphonate-related osteonecrosis of the jaw (BRONJ) is defined as an area of exposed bone in the maxillofacial region that does not heal within 8 weeks after its identification by a health care provider, in a patient who is receiving or has previously been receiving bisphosphonates and who has not had radiation therapy to the craniofacial region.<sup>1</sup>

The bisphosphonates currently available on the Canadian market for intravenous (IV) administration are listed in **Table 1**.<sup>2</sup>

# Management Advice

# Dental Management of Patients Receiving IV Bisphosphonate Therapy

The risk of BRONJ appears to range between 1% and 10% in patients receiving IV bisphosphonate treatment.<sup>1</sup> Any patient receiving such therapy should be informed of the signs and symptoms of BRONJ. In addition, before the IV bisphosphonate therapy is started, the patient should undergo a dental evaluation by a qualified dental professional, and dental recall examinations should be performed throughout the course of bisphosphonate therapy. The frequency of such examinations will be dictated by the patient's clinical and dental status. It is also important to identify patients with risk factors for BRONJ: dental extraction and/or oral bone surgery; poorly fitting dental appliances; intraoral trauma; presence of tori or other bony exostoses; pre-existing dental or periodontal disease; older age (> 65 years); prolonged exposure to bisphosphonate therapy; concomitant use of estrogen or glucocorticoids; comorbid conditions (e.g., malignancy); alcohol and/or tobacco use.<sup>1</sup>

Patients with cancer who are receiving IV pamidronate and/or zoledronic acid are at the greatest risk for BRONJ.<sup>1</sup>

If the patient's situation permits, invasive dental procedures should be performed before the IV bisphosphonate therapy is started, with followup at 14–21 days to ensure complete healing at the surgical site. The following sections outline treatment recommendations for patients who are already receiving IV bisphosphonate therapy.<sup>1,3</sup>

#### Restorative and Prosthetic Dentistry

All restorative procedures may be performed. At present, there is no evidence that malocclusion or occlusal forces increase the risk of BRONJ. Prosthodontic appliances should be adjusted for fit to avoid mucosal irritation.

# Periodontal Diseases

Nonsurgical therapy is preferred (such as scaling and root planing). Periodontal surgery is not recommended. When necessary, surgical treatment should be aimed primarily at obtaining access to root surfaces.

# Oral and Maxillofacial Surgery

Whenever possible, nonsurgical endodontic or periodontal therapy is preferred to extraction, unless there is a risk of aspiration. Elective dento-alveolar surgical procedures, such as implant placement, reduction of tori and extraction of asymptomatic teeth, should be avoided. When an extraction or surgery is necessary, conservative surgical technique, with primary tissue closure, should be considered. The greater incidence of BRONJ in the mandible than the maxilla, especially in the posterior region of the mouth, must be taken into account in the decision to perform surgery.

#### Endodontics

For salvageable teeth, endodontic treatment is preferred to extractions or surgical manipulation. Manipulation beyond the apex should be avoided. Surgical procedures should be guided using the same recommendations mentioned in the section "Oral and Maxillofacial Surgery."

#### Considerations for Any Surgical Procedure

Patients should use a chlorhexidine-containing rinse immediately before and after surgical procedures. Systemic antibiotic therapy may be considered for perioperative prophylaxis or if there is evidence of infection (and should follow the guidelines of the American Dental Association<sup>3</sup>) (**Table 2**).

 Table 1
 Bisphosphonates currently available in Canada for intravenous administration<sup>2</sup>

Generic name	Brand name	Indications
Clodronate	Bonefos, Clasteon	Bone metastases of malignant tumours, hypercalcemia of malignancy
Pamidronate	Aredia	Bone metastases of malignant tumours, hypercalcemia of malignancy, multiple myeloma, Paget's disease
Zoledronic acid	Aclasta	Paget's disease
	Zometa concentrate	Bone metastases of malignant tumours, hypercalcemia of malignancy, multiple myeloma

#### Table 2 Proposed antibiotic therapy<sup>3</sup>

Patient's penicillin status	Suggested antibiotic	Oral regimen
Not allergic to penicillin	Amoxicillin	500 mg t.i.d. for 14 days
	May be combined with metronidazole	250 mg t.i.d. for 14 days
Allergic to penicillin	Clindamycin	300 mg t.i.d. for 14 days
	Azithromycin	250 mg t.i.d. for 10 days



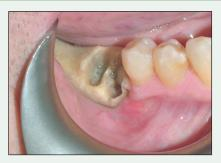

**Figure 1:** A 69-year-old man with necrotic bone and no healing 3 months after extraction of a tooth. The patient had prostate cancer and was receiving zoledronic acid. Photo courtesy of Drs. Emery and Pompura.

# Dental Management of Patients with BRONJ

If BRONJ is suspected but not yet confirmed (e.g., duration of unhealed exposed bone less than 8 weeks; **Fig. 1**), the patient should be followed carefully. Additional common findings include pain, swelling, paresthesia, suppuration, soft-tissue ulceration, intraoral or extraoral sinus tracks, and loosening of teeth. Radiographic findings can vary from changes in bone density to no obvious alteration to the bone pattern.

The differential diagnosis for BRONJ includes gingivitis, periodontal diseases (e.g., necrotizing ulcerative periodontitis), osteomyelitis, sinusitis, temporomandibular disorder, trauma, periapical lesions, osteoradionecrosis, bone tumours and metastasic lesions.

Standard radiography such as panoramic and periapical radiography may help in the detection of BRONJ in the early stages. Computed tomography may also be considered. No imaging is required for patients with established clinical evidence of BRONJ.

The dental professional should alert the patient's physician to the diagnosis and should report cases of BRONJ to the appropriate agencies, such as the manufacturer of any agent implicated. There is no published evidence to suggest that discontinuation of bisphosphonates will promote resolution of BRONJ.

If pain is present, it should be managed appropriately with nonsteroidal anti-inflammatory drugs or narcotic analgesics. The patient should be advised to use chlorhexidine (0.12%) or another similar oral antimicrobial rinse, and systemic antibiotic therapy may be prescribed if there is evidence of secondary infection. Establishing and maintaining good oral hygiene is essential.

Any patient with established BRONJ needing surgical procedures should be referred to an oral and maxillofacial surgeon, who may consult other qualified specialists as appropriate. Any dentoalveolar surgical procedure (i.e., extractions, implants or apical surgery) should be avoided since the surgical sites will likely result in additional areas of exposed necrotic bone. However, loose teeth should be removed from the exposed bone if there is a danger of aspiration. Similarly, loose segments of bony sequestra should be removed, but without exposing uninvolved bone. Sharp bone edges should be removed, to prevent trauma to the adjacent soft tissues. Segmental jaw resection may be required for symptomatic patients with large segments of necrotic bone or pathologic fracture. 🔶

# **THE AUTHORS**



*Ms. Li* is a fourth-year dental student at the faculty of dentistry, McGill University, Montreal, Quebec..



*Ms. Dai* is a fourth-year dental student at the faculty of dentistry, McGill University, Montreal, Quebec.



**Dr. Head** is an associate professor at the faculty of dentistry, McGill University, Montreal, Quebec.



**Dr. McKee** is a professor at the faculty of dentistry, McGill University, Montreal, Quebec.



**Dr. Tran** is an assistant professor at the faculty of dentistry, McGill University, Montreal, Quebec. Email: simon.tran@mcgill.ca

#### References

1. Khosla S, Burr D, Cauley J, Dempster Dw, Ebeling PR, Felsenberg D, and others. Bisphosphonate-associated osteonecrosis of the jaw: report of a task force of the American Society for Bone and Mineral Research. *J Bone Miner Res* 2007; 22(10):1479–90.

2. Compendium of Pharmaceuticals and Specialties (CPS): the Canadian Drug Reference for Health Professionals. 42nd ed. Ottawa (ON): Canadian Pharmacists Association; 2007.

3. American Dental Association Council on Scientific Affairs. Dental management of patients receiving oral bisphosphonate therapy: expert panel recommendations. *J Am Dent Assoc* 2006; 137(8):1144–50.

#### **Further Reading**

Advisory Task Force on Bisphosphonate-Related Osteonecrosis of the Jaws, American Association of Oral and Maxillofacial Surgeons. American Association of Oral and Maxillofacial Surgeons position paper on bisphosphonate-related osteonecrosis of the jaws. J Oral Maxillofac Surg 2007; 65(3):369–76.

Migliorati CA, Casiglia J, Epstein J, Jacobsen PL, Siegel MA, Woo SB. Managing the care of patients with bisphosphonateassociated osteonecrosis: an American Academy of Oral Medicine position paper. J Am Dent Assoc 2005; 136(12):1658–68.

# QUESTION 3

# Which digital intraoral sensor is better?

# Background

There are 2 types of intraoral sensors: direct sensors and storage phosphor sensors. Direct sensors, whether they use charge-couple-device or complementary metal oxide semiconductor technology, are equivalent in terms of image quality.<sup>1</sup> Image display is instantaneous as these sensors are connected to a computer. The storage phosphor sensor is a plate, with dimensions comparable to those of conventional film; images are obtained when the plate is inserted into and read by a scanner.

Several experts believe that today's sensors are reaching their technological limits. Both direct

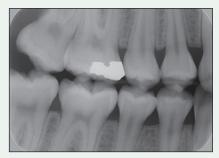

**Figure 1:** Interproximal image taken with a storage phosphor sensor.

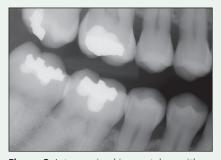

**Figure 3:** Interproximal image taken with a direct sensor.

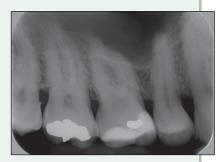

**Figure 2:** Periapical image taken with a storage phosphor sensor.

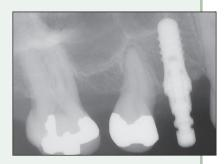

**Figure 4:** Periapical image taken with a direct sensor.

A patient brochure on bisphosphonates produced by McGill University's faculty of dentistry is available online at www.cda-adc.ca/jcda/vol-74/ issue-7/617.html.

and storage phosphor sensors are capable of producing diagnostic images for the tasks dentists perform daily, such as diagnosing caries, identifying periapical lesions and evaluating periodontal bone loss (**Figs. 1–4**).<sup>2–7</sup>

#### **Digital Sensor Characteristics**

The characteristics of digital sensors that have an impact on image quality are contrast resolution, spatial resolution, latitude and sensitivity.

Contrast resolution is the ability to detect differences between shades of grey. Theoretically, a sensor capable of capturing more shades of grey (greater bit depth) is better. However, because

> computer monitors display only 8-bit images, in practice there will be no difference between intraoral sensors that capture 8-bit images (256 levels of grey), 12-bit images (4,096 levels of grey) and 14-bit images (16,384 levels of grey).<sup>8,9</sup> In addition, the number of grey shades differentiated by the human eye is between 32 and 60.<sup>10</sup>

> Spatial resolution is the ability to capture details and is measured in line-pairs per millimetre (lp/mm). Film achieves a resolution of up to 20 lp/mm. Newer sensors with a pixel size of 20  $\mu$ m are able to resolve 25 lp/mm. Storage phosphor systems achieve a lower resolution than direct sensors. Most dentists can perceive 6 lp/mm and up to 10–12 lp/mm with magnification; images magnified above that become pixilated and non-diagnostic. Digital sensors available today have a resolution of 7 lp/mm or more.<sup>11</sup>

Latitude is the ability of digital receptors to provide diagnostic images

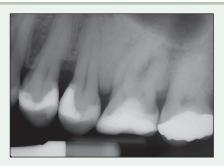

**Figure 5:** This image, taken with a direct sensor, doesn't show tooth apices.



Figure 6: From left: size 2 direct sensor, size 2 plate for a storage phosphor sensor and size 2 film.

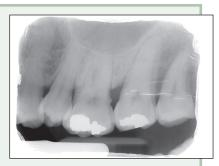

Figure 7: Storage phosphor sensor plate that is scratched and damaged at the edges.

with a range of exposures. A disadvantage of conventional film is that it is easily overexposed or underexposed. Although the latitude of direct sensors is comparable to that of film, storage phosphor sensors have a greater latitude and, under normal conditions, images are unlikely to be overexposed or underexposed.<sup>10</sup> The downside is the greater dose of radiation that patients will receive if greater exposure is used consistently.<sup>12</sup>

Sensitivity is the amount of exposure required to produce an image. The more sensitive the receptor, the less exposure is required. One wellknown advantage of intraoral digital radiography is the lower dose of radiation to which patients are exposed. The most sensitive intraoral film available is F-speed. Storage phosphor systems can produce images using half the exposure necessary with F-speed film. Direct systems require more exposure than storage phosphor systems, but less than F-speed film.

All imaging software products offer a range of tools for dentists to use to enhance their images. However, the goal is to acquire good-quality diagnostic images that require no enhancement, as modifying images may have deleterious effects.<sup>13,14</sup> Clear task-specific indications for the various enhancement tools have yet to be developed.

### **Management Advice**

# **Direct Systems**

# Advantages

- Instantaneousness
- Additional images can be obtained without removing the sensor from the mouth
- Spatial resolution superior to storage phosphor

# Disadvantages

• Sensors are expensive and fragile

- Physical properties of the sensor: thick, rigid, attached cable. Positioning devices are available for all direct sensors to allow the device to be placed parallel to the teeth. However, this technique is not always possible, particularly for patients with a narrow palate. Reverting to the bisecting technique is more frequent than with film. Missed apices are a common problem, particularly for new users of this technology (**Fig. 5**). The presence of the cable makes obtaining an image of vertical bitewings almost impossible.
- More than one size sensor will be needed. Most companies offer size 1 and 2 sensors whose active areas are smaller than their film counterparts. Some companies now offer a size 0 sensor for pediatric applications. Size 2 sensors are required for interproximal examinations to view the bone level, but obtaining a distal image of the canines with these large sensors is challenging (Fig. 3).
- More exposures are required compared with film because of the smaller active surface area of direct sensors and difficulties in positioning (**Fig. 6**).
- The learning curve is greater than with storage phosphor sensors.

# Storage Phosphor Systems

# Advantages

- Latitude superior to direct sensors and film
- Sensitivity superior to direct sensors and film
- Sensor thickness and flexibility are comparable to those of film
- Plates available in sizes 0 to 4
- Plates compatible with standard positioning devices for obtaining periapical, horizontal and vertical interproximal radiographs

• Transition from film to storage phosphor is simple

Disadvantages

- Spatial resolution inferior to that of direct sensors
- Scanning of exposed plates is required. Scanning time increases with the size and number of plates and required resolution
- Space for the scanner is required, preferably in a dimmed environment as exposed plates are sensitive to light
- With handling, plates become scratched and damaged at the edges (Fig. 7) and must be replaced regularly<sup>15</sup>

#### Lighting Requirements

The lighting conditions under which images are interpreted must be considered. Dental operatories are generally equipped with high ambient light; this must be reduced to create an environment suitable for analysis of digital images.<sup>16</sup> Adjusting the contrast and brightness of monitors will also improve image quality.<sup>17</sup> Cathode ray tube monitors tend to lose brightness with time.

#### **Transition Period**

Regardless of the system selected, expect a transition period to adapt to looking at digital images, which appear to have less detail. The evidence shows that the information needed to make common diagnoses is there. The medical profession adopted digital radiology to replace conventional plain films before the dental profession, possibly because radiologists were used to reading computed tomography and magnetic resonance imaging scans on monitors. However, as stated by Ludlow and Mol, "It is no longer a matter of *if* but rather *when* the majority of dental offices will use digital imaging."<sup>11</sup>

#### **THE AUTHOR**



**Dr. Marie Dagenais** is an oral and maxillofacial radiologist at the faculty of dentistry, McGill University, Montreal, Quebec. Email: marie. dagenais@mcgill.ca

#### References

1. Kitagawa H, Scheetz JP, Farman AG. Comparison of complementary metal oxide semiconductor and charge-coupled device intraoral X-ray detectors using subjective image quality. *Dentomaxillofac Radiol* 2003; 32(6):408–11.

2. Kullendorff B, Nilsson M, Rohlin M. Diagnostic accuracy of direct digital dental radiography for the detection of periapical bone le-

sions: overall comparison between conventional and direct digital radiography. *Oral Surg Oral Med Oral Pathol Oral Radiol Endod* 1996; 82(3):344–50.

3. Nair MK, Ludlow JB, Tyndall DA, Platin E, Denton G. Periodontitis detection efficacy of film and digital images. *Oral Surg Oral Med Oral Pathol Oral Radiol Endod* 1998; 85(5):608–12.

4. Abreu M Jr, Mol A, Ludlow JB. Performance of RVGui sensor and Kodak Ektaspeed Plus film for proximal caries detection. *Oral Surg Oral Med Oral Pathol Oral Radiol Endod* 2001; 91(3):381–5.

5. Khan EA, Tyndall DA, Ludlow JB, Caplan D. Proximal caries detection: Sirona Sidexis versus Kodak Ektaspeed Plus. *Gen Dent* 2005; 53(1):43–8.

6. Haiter-Neto F, dos Anjos Pontual A, Frydenberg M, Wenzel A. A comparison of older and newer versions of intraoral digital radiography systems: diagnosing noncavitated proximal carious lesions. *J Am Dent Assoc* 2007; 138(10):1353–9, quiz 1382–3.

7. Tsesis I, Kamburoglu K, Katz A, Tamse A, Kaffe I, Kfir A. Comparison of digital with conventional radiography in detection of vertical root fractures in endodontically treated maxillary premolars: an ex vivo study. *Oral Surg Oral Med Oral Pathol Oral Radiol Endod* 2008; 106(1):948–52. Epub 2008 Mar 4.

8. Halazonetis DJ. What do 8-bit and 12-bit grayscale mean and which should I use when scanning? *Am J Orthod Dentofac Orthop* 2005; 127(3):387–8.

9. Wenzel A, Haiter-Neto F, Gotfredsen E. Influence of spatial resolution and bit depth on detection of small caries lesions with digital receptors. *Oral Surg Oral Med Oral Pathol Oral Radiol Endod* 2007; 103(3):418–22. Epub 2006 Aug 2.

10. Sanderink GC. Intra-oral and extra-oral digital imaging: an overview of factors relevant to detector design. In: Nuclear instruments and methods in physics research. Section A, Accelerators, spectrometers, detectors and associated equipment. 2003; 509(1–3):256–61.

11. Ludlow JB, Mol A. Digital imaging. In: White SC, Pharoah MJ, editors. Oral radiology, principles and interpretation. 5th ed. St Louis: Mosby; 2004. p. 225–44.

12. Berkhout WE, Beuger DA, Sanderink GC, van der Stelt PF. The dynamic range of digital radiographic systems: dose reduction or risk of overexposure? *Dentomaxillofac Radiol* 2004; 33(1):1–5.

13. Tyndall DA, Ludlow JB, Platin E, Nair M. A comparison of Kodak Ektaspeed Plus film and the Siemens Sidexis digital imaging system for caries detection using receiver operating characteristic analysis. *Oral Surg Oral Med Oral Pathol Oral Radiol Endod* 1998; 85(1):113–8.

14. Kullendorff B, Nilsson M. Diagnostic accuracy of direct digital dental radiography for the detection of periapical bone lesions. II. Effects on diagnostic accuracy after application of image processing. *Oral Surg Oral Med Oral Pathol Oral Radiol Endod* 1996; 82(5):585–9.

15. Bedard A, Davis TD, Angelopoulos C. Storage phosphor plates: how durable are they as a digital dental radiographic system? *J Contemp Dent Pract* 2004; 5(2):57–69.

16. Kutcher MJ, Kalathingal S, Ludlow JB, Abreu M Jr, Platin E. The effect of lighting conditions on caries interpretation with a laptop computer in a clinical setting. *Oral Surg Oral Med Oral Pathol Oral Radiol Endod* 2006; 102(4):537–43. Epub 2006 Jun 19.

17. Hellén-Halme K. Quality aspects of digital radiography in general dental practice. *Swed Dent J Suppl* 2007; (184):9–60.

# QUESTION 4

Is the choice of attachment for implant overdentures influenced by the angulation of the implant?

# Background

he treatment of edentulous patients with implant-retained or implant-supported removable prostheses yields satisfactory results in terms of both masticatory function and patient satisfaction. However, maintenance is a concern, especially during the first year of denture wear, regardless of the type of attachment (bar, magnets or stud). Some researchers have reported the need for frequent reactivation of loose components and replacement of fractured matrices and patrices.<sup>1</sup> Manufacturers recommend specific positioning and angulation of implants planned for overdentures to ensure predictable retention of the attachment and to prevent premature wear and fatigue, thereby reducing maintenance.

In determining implant angulation, an anatomic plane such as Camper's plane, the Frankfurt

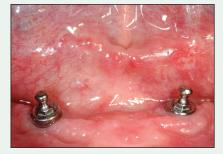

**Figure 1:** Excessive between-implant angulation is detectable during an intraoral inspection.

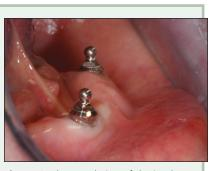

**Figure 2:** The angulation of the implants should also be evaluated in relation to the sagittal plane.



**Figure 3:** Implant angulation can also be assessed with the aid of plastic pin extensions and an angle measurement guide on a study cast. The implant on the right side had an inclination of about 20° projected on the frontal plane in relation to the residual ridge.



**Figure 4:** Assessment of implant angulations projected on the sagittal plane in the laboratory.

plane or the mandibular plane can be chosen as a reference.<sup>2</sup> The occlusal plane of the existing or planned prosthesis would also be an adequate reference for measuring the angulation of implants or planning their ultimate position.

It has been suggested that implants should be placed as parallel to the path of insertion of the overdenture and as perpendicular to its occlusal plane as possible. Positioning the implants in accordance with these references facilitates denture insertion and avoids excessive nonaxial loading.

Because of differences in the size and shape of the residual ridge and the maxillomandibular relation, ideal angulation of the implants during placement can be difficult or impossible to achieve. In a preliminary study,<sup>3</sup> 19% of the implants evaluated had an angulation of 90° to the reference plane, 11% had a lingual inclination and 70% were

inclined labially. **Figure 1** illustrates divergent inclines with 2 implants.

Other studies have shown that between-implant divergence or convergence of about 10° is technically manageable, but excessive wear of the attachments has been described with greater angulation. Labial inclination superior to 6.5° and lingual inclination superior to 6° in relation to the sagittal plane were associated with more repairs, whereas there was no difference in the incidence of adjustments or repairs associated with angulations projected on the frontal plane.<sup>4</sup> Treatment failure can also be related to mechanical weakness of the attachment system employed.

# Assessing Implant Angulation Intraoral Assessment

Plastic or metallic extension pins can be connected to the implants to allow angulation to be evaluated directly, with the implant in the patient's mouth. Angulation of the implants is then estimated by visually comparing the direction of the extension pins and standard marks on an instrument with preset angu-

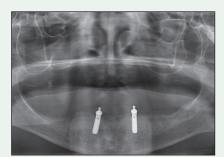

**Figure 5:** Moderate inclination of the right-side implant is evident in a frontal panoramic view.

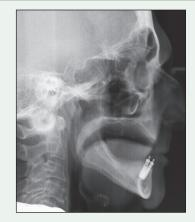

**Figure 6:** Teleradiography of the same patient as depicted in Fig. 5 shows moderate discrepancy of the implant positions projected on the sagittal plane.

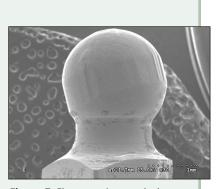

**Figure 7:** Electron micrograph shows that this ball attachment has become worn after 8 years in function. Note the position and direction of the worn surfaces, about 20° to the long axis of the attachment. (Original magnification ×30.)

lations. The device can be positioned on top of the residual ridge, behind the implants, or it can be aligned with the bipupilar plane. This manoeuvre is easy to perform when estimating angulations projected on the frontal plane but is more difficult for angulations on the sagittal plane because the cheeks and lips interfere (**Fig. 2**).

#### Laboratory Assessment

The device described above can also be used to estimate implant angulations on a dental cast, obtained by pouring an impression of the arch with dental stone (**Figs. 3** and **4**). Alternatively, a protractor can be used, which will yield a more accurate measurement of the angle.

#### Radiographic Assessment

Panoramic radiography (**Fig. 5**) and teleradiography (**Fig. 6**) permit evaluation of the direction of the implants relative to a reference plane, such as an anatomic or denture occlusal plane, and measurement of between-implant angulation.

#### **Choice of Attachment System**

When the location and alignment of the implants are adequate, the choice of attachments should be based on clinical criteria such as the degree of retention required, the number of implants and the available prosthetic space.

# Minor Discrepancies in Between-Implant Angulation

In cases of minor or mild discrepancies in between-implant angulation, the following principles should be observed:

- The matrix parts of ball attachments should be oriented according to a common path of insertion for the individual abutments before the application of acrylic.
- Matrix components with special designs to tolerate between-implant angulation discrepancies are commonly available. Plastic parts with specific levels of resiliency, which are designed to tolerate divergence or convergence between implants of up to 40°, are available for some systems, particularly the cylindrical designs.

It should be emphasized that the amount of wear in cases of between-implant angulation discrepancies is directly related to the magnitude of the angle (**Fig. 7**).

# Significant Discrepancies in Between-Implant Angulation

In cases of significant between-implant angulation discrepancies:

• For some systems, special attachment abutments are manufactured with different angulations to compensate for discrepancies. Some of these can be rotated before being tightened in place, which adds flexibility in the search for an ideal attachment position.

Magnet or bar attachments can be used in selected cases. For the magnetic type, lack of a mechanical engagement between matrix and patrix prevents problems related to implant angulation, providing a workable solution in even the most severe cases. However, less reliable retention and maintenance problems, such as wear of components and corrosion of the magnetic alloys, have been frequently reported as the main disadvantages of these systems. Bar-clip attachments are another option when angulation of implants is excessive. An adequate path of insertion and adequate retention for overdentures can be easily achieved by splinting the implants with a metallic bar, although this type of attachment usually requires more vertical and between-implant space. It also costs more, requires extra laboratory and chairside time, and is often more difficult for patients to clean than the stud type of attachment.

# Conclusions

The angulation of dental implants can have a clinically relevant effect on the attachment system for implant overdentures. To prevent excessive wear of the attachment components, loss of retention, maintenance problems and unnecessary costs, the most effective system should be chosen after careful assessment of implant angulation.

#### **THE AUTHORS**



**Dr. Olivier Fromentin** is a professor in the department of prosthodontics, UFR d'odontologie, University Paris 7 Denis Diderot, and Service d'odontologie, Hôtel-Dieu AP-HP, Paris, France. He is presently visiting professor at the faculty of dentistry, McGill University, Montreal, Quebec.



**Dr. Claire Lassauzay** is a professor in the department of prosthodontics, University d'Auvergne, EA 3847, UFR d'odontologie, and CHU Clermont-Ferrand, Service d'odontologie, Hôtel-Dieu, Clermont-Ferrand. She is presently visiting professor at the faculty of dentistry, McGill University, Montreal, Quebec.



**Dr. Samer Abi Nader** is a professor of prosthodontics and director of the division of restorative dentistry, faculty of dentistry, McGill University, Montreal, Quebec. He also maintains a part-time private practice in prosthodontics.



**Dr. Rubens F. Albuquerque Jr.** is a professor in integrated clinics in the faculty of dentistry of Ribeirão Preto, University of São Paulo, Brazil. He is also a visiting professor of prosthodontics at the faculty of dentistry, McGill University, Montreal, Quebec. Email: rubens.albuquerque@mcgill.ca

#### References

1. Trakas T, Michalakis K, Kang K, Hirayama H. Attachment systems for implant retained overdentures: a literature review. *Implant Dent* 2006 Mar; 15(1):24–34.

 Krennmair G, Fürhauser R, Krainhöfner M, Weinländer M, Piehslinger E. Clinical outcome and prosthodontic compensation of tilted interforaminal implants for mandibular overdentures. *Int J Oral Maxillofac Implants* 2005; 20(6):923–9.

3. Mericske-Stern R. Forces on implants supporting overdentures: a preliminary study of morphologic and cephalometric considerations. *Int J Oral Maxillofac Implants* 1993; 8(3):254–63.

4. Walton JN, Huizinga SC, Peck CC. Implant angulation: a measurement technique, implant overdenture maintenance, and the influence of surgical experience. *Int J Prosthodont* 2001; 14(6):523–30.